



Western
UNIVERSITY • CANADA

Remote Endarterectomy: When Everything Old Is New Again

April 4, 2025

Dr. John Landau
Division of Vascular Surgery
& Critical Care Medicine

Disclosures

- I have the following relationships with commercial interests:
 - **Consulting Fees:** Abbott, Terumo

Disclosures







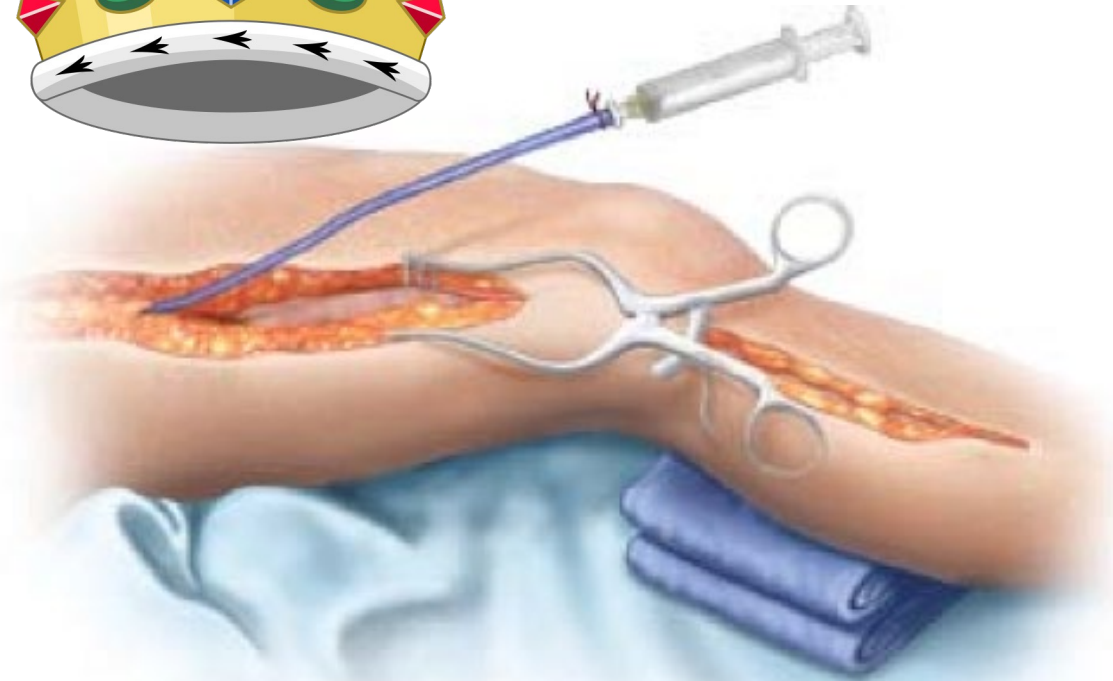

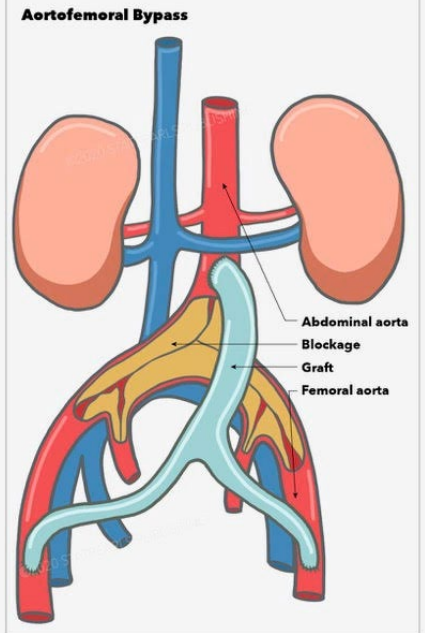

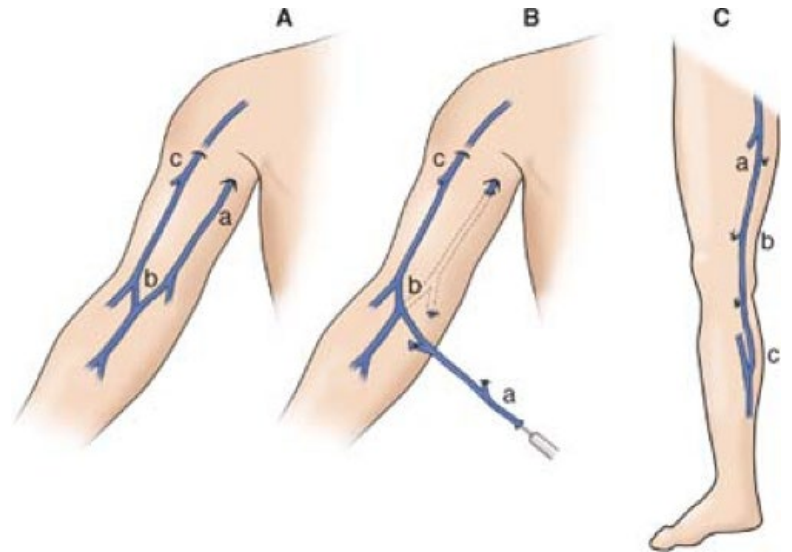

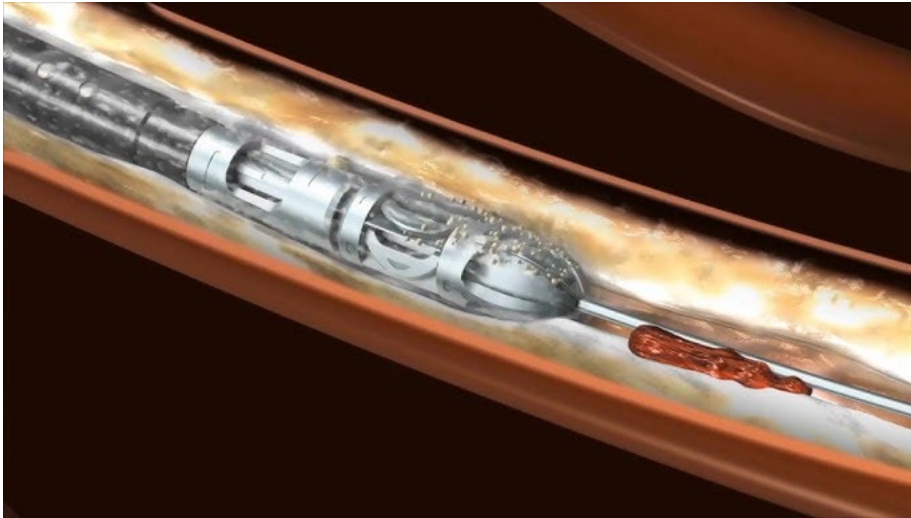

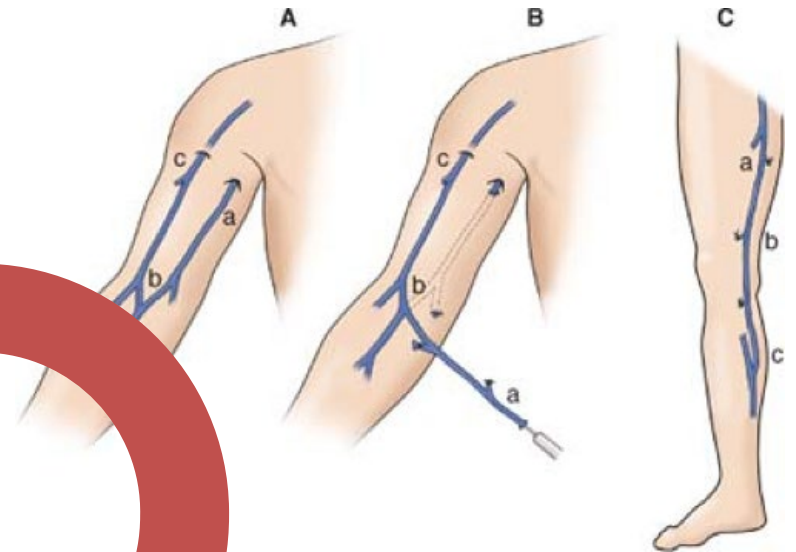

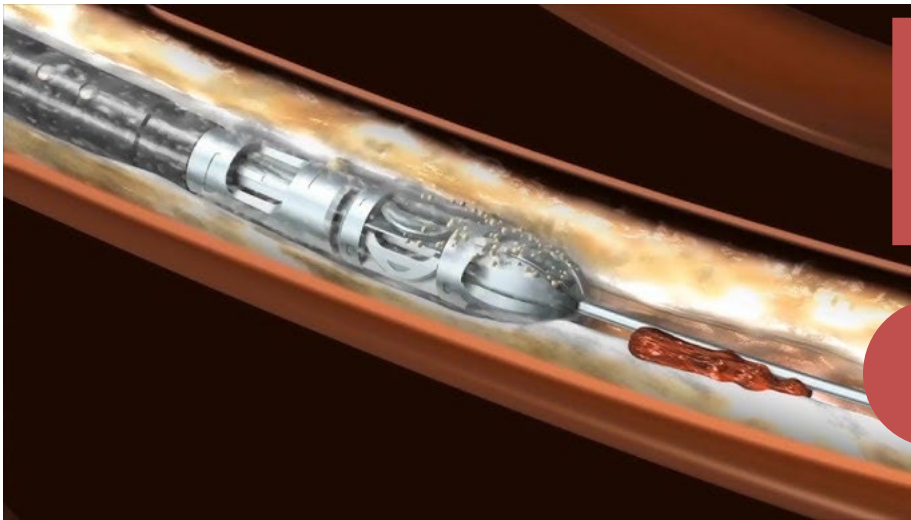

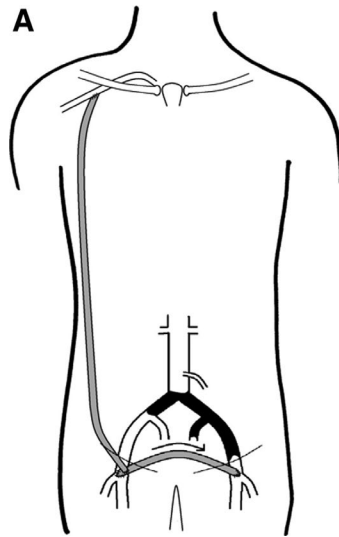

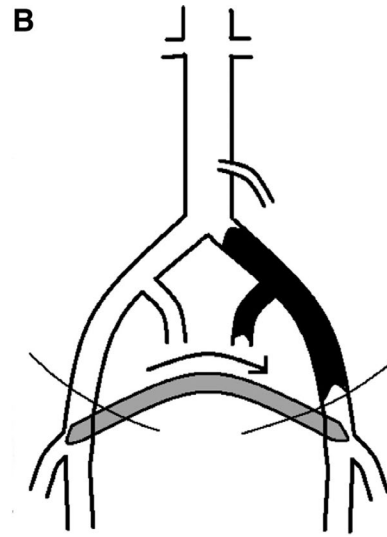

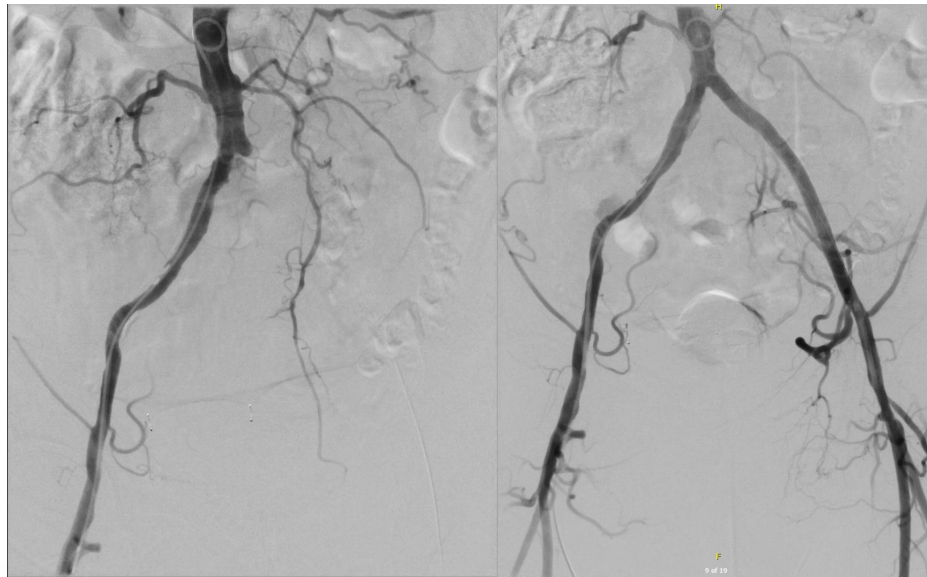

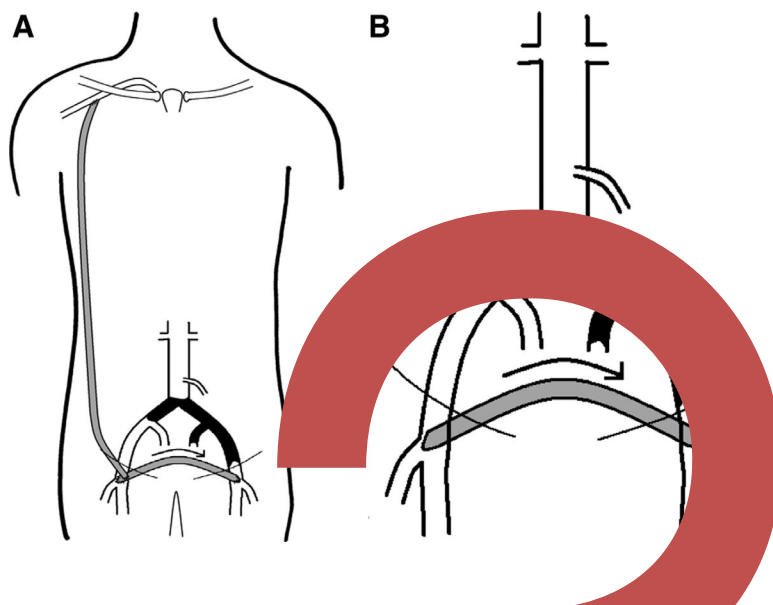

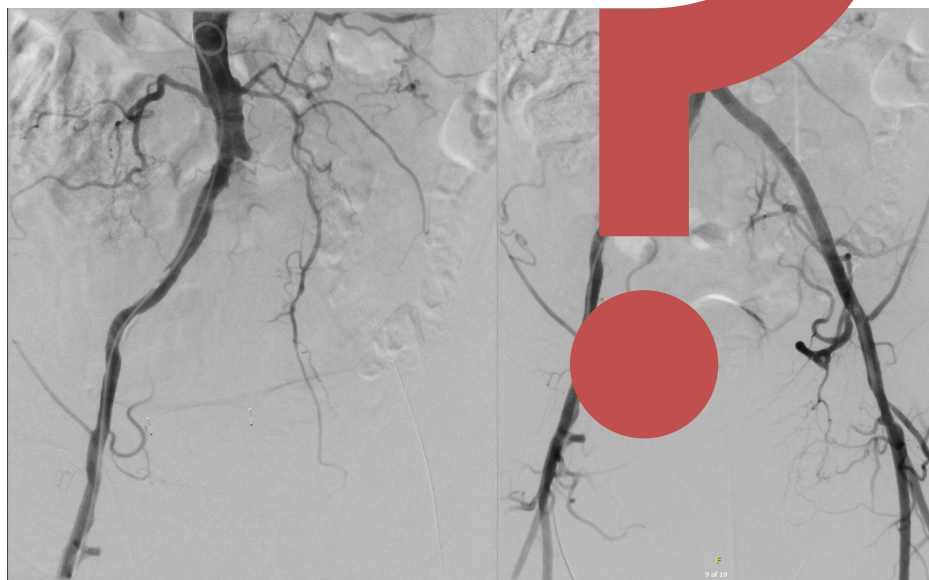

Hybrid-based iliofemoral endarterectomy for severe and complete iliofemoral occlusive disease

Journal of Vascular Surgery
March 2021

Jessica M. Gowing, MD,^a Michael J. Heidenreich, MD,^b Crystal M. Kavanagh, MD,^c and
Abdulhameed Aziz, MD,^b *Ypsilanti, Mich; and Toronto, Ontario, Canada*



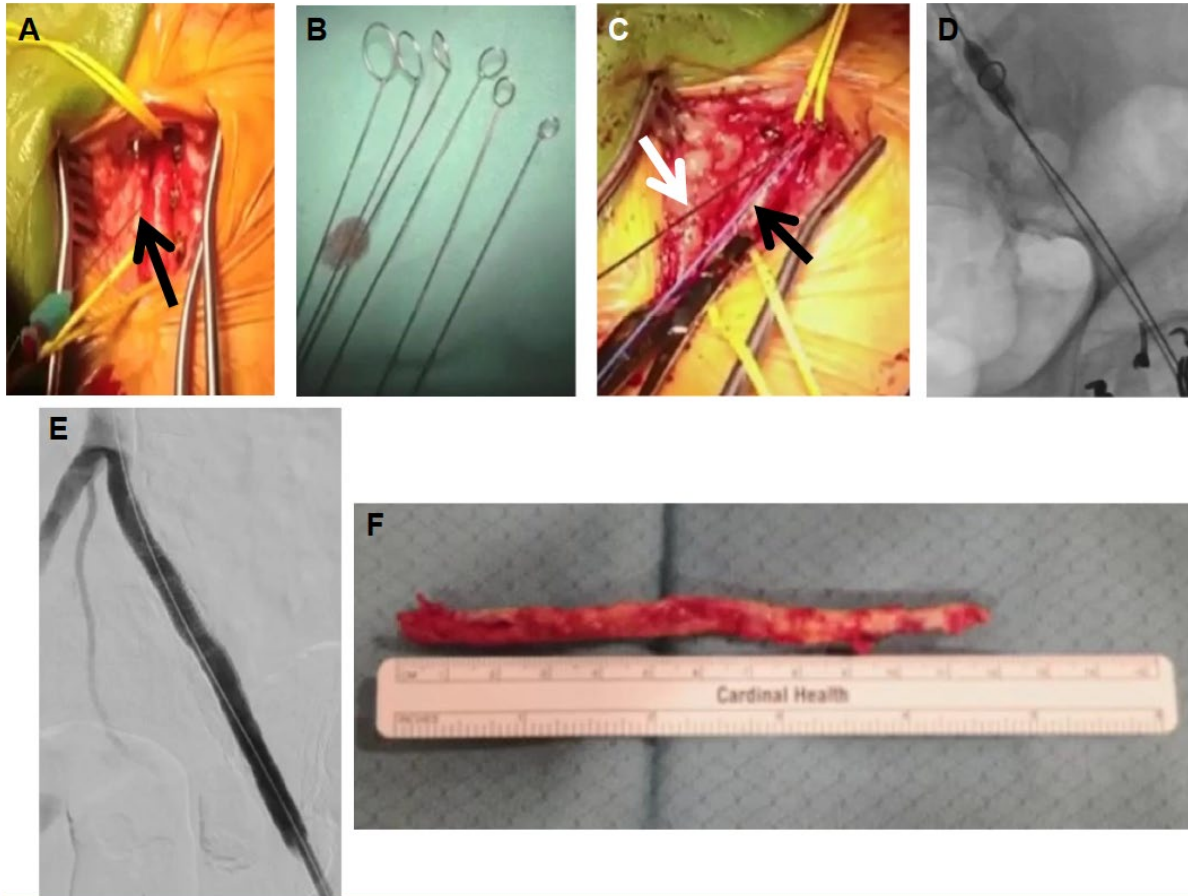

Radical Open Femoral-Popliteal Endarterectomy with Vein Onlay Graft

CHARLES D. HAFNER, M.D., M.S.; JOHN J. CRANLEY, M.D.; RAYMOND J. KRAUSE, M.D., AND
EDWARD S. STRASSER, M.D., CINCINNATI

Presented at the 19th Annual Meeting of the
Central Surgical Association, Cincinnati, Feb. 21-
24, 1962.

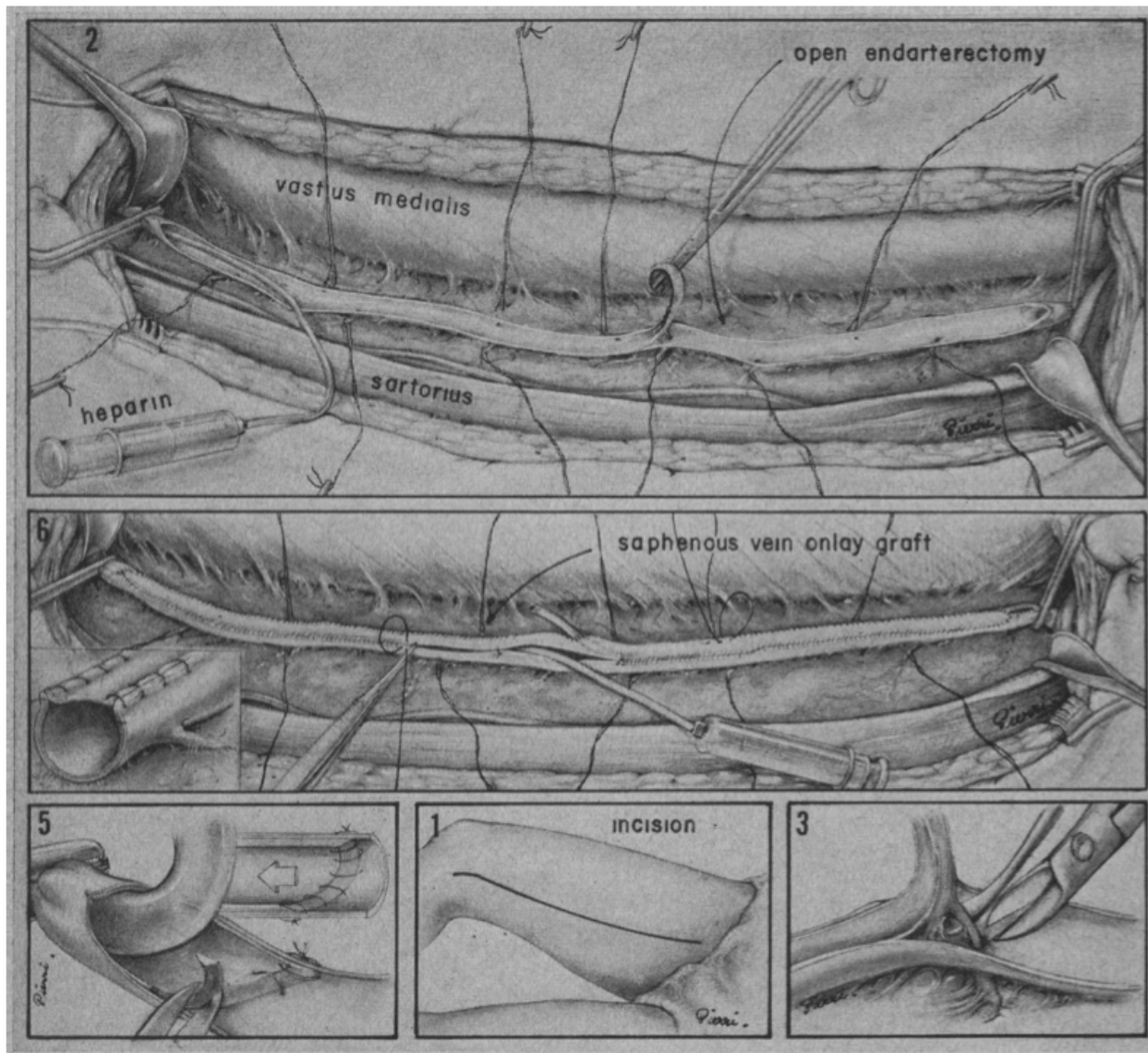

Fig. 4.—Large intact specimen measuring 40 cm. removed from the common femoral down to the midpopliteal artery.



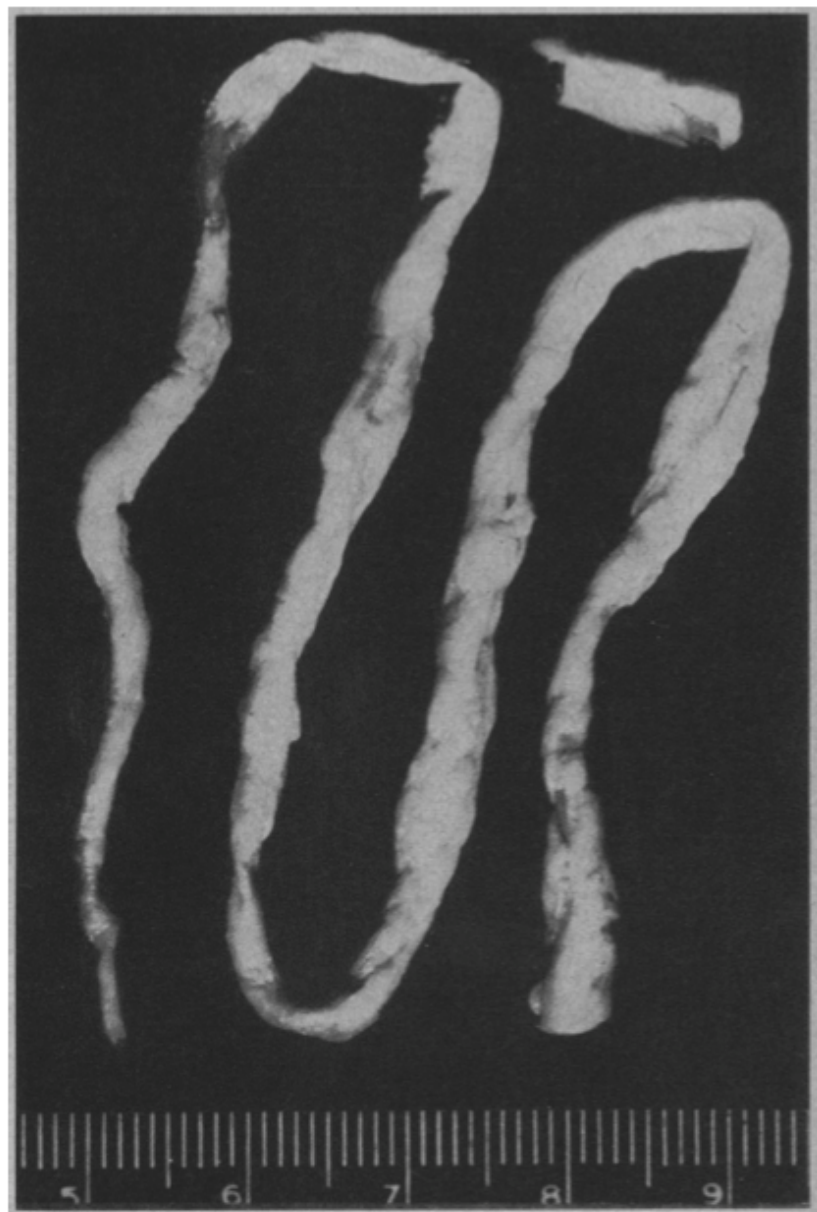

THROMBOENDARTERECTOMY FOR ATHEROSCLEROTIC BLOCKAGE OF FEMORAL AND POPLITEAL ARTERIES

21 MARCH 1959

H. S. SHUCKSMITH

T.D., M.B., B.Sc. Leeds, F.R.C.S.

SURGEON, GENERAL INFIRMARY AND ST. JAMES' HOSPITAL, LEEDS

G. WILSON

M.B. Leeds, F.R.C.S.

SENIOR SURGICAL REGISTRAR, UNITED LEEDS HOSPITALS

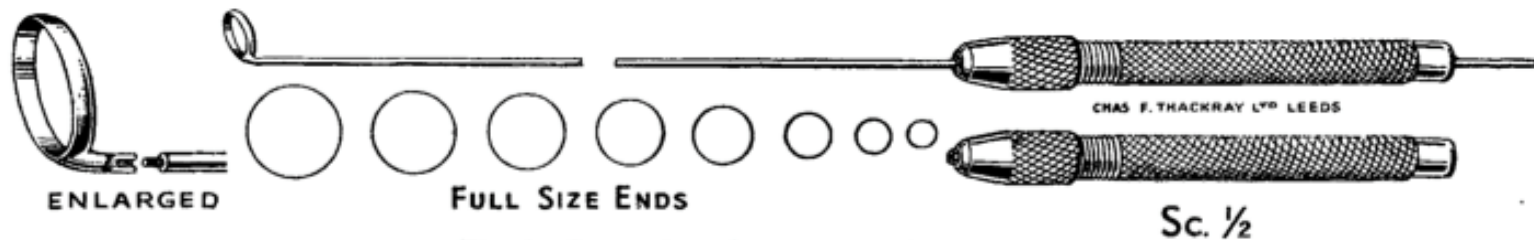

Fig. 1—Cannon's endarterectomy instruments.





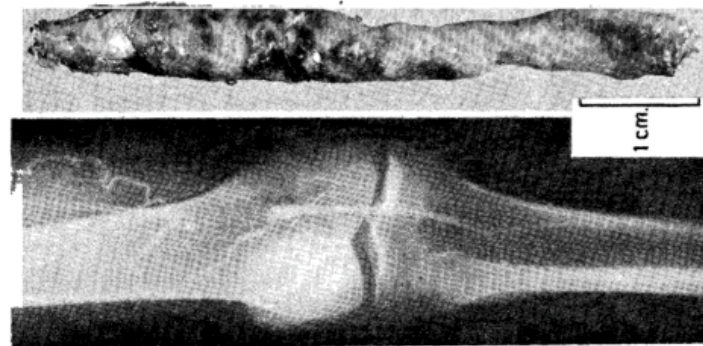

- Cost of this entire resterilizable tray = less than the cost of *one peripheral endo case*

**Step 1 – Try it out when you don't
need to rely on it**

**Step 2 – Pick an anatomically ideal
first case, leave a safety net**

